Management of Cubitus Varus Deformity in Children by Closed Dome Osteotomy

PARTAP SINGH VERKA¹, UJJWAL KEJARIWAL², BIJENDRA SINGH³

ABSTRACT

Introduction: Supracondylar fractures are the most common elbow injuries in skeletally immature children between 5-10 years of age and cubitus varus deformity is the most common late complication. Cubitus varus or bow elbow or gunstock deformity is the result of malunion occurring as a complication of supracondylar fracture of the humerus. Various type of corrective osteotomies are used of which lateral closed wedge French osteotomy is commomly used which has its own complications like lateral condylar prominence, unsightful scar and limitation of movement. Closed dome osteotomy is a technique which overcomes these complications. This surgery is done with simple readily available instruments in the orthopaedic operation theatre with no special requirements for instrumentation.

Aim: This study was done to study the results of closed dome osteotomy for correction of cubitus varus deformity, after malunited supracondylar fracture of humerus in children.

Materials and Methods: This study included 25 children of either sex with malunited supracondylar fracture of distal humerus having cubitus varus deformity admitted in orthopaedics department. After appropriate pre operative assessment, closed dome osteotomy was done and post operatively X-ray of patients was taken and carrying angle and Lateral Condylar Prominence Index (LCPI) were calculated. Patients were re-assessed at complete union and results were calculated as per Mitchell and Adams criteria.

Results: In our study of 25 patients, 68% were males, 32% were females. Majority (84%) of patients were in the age group of 5-10 years. Carrying angle post operatively was 0-10° valgus in 64% of patients while 36% had 10-20° valgus. LCPI changed post operatively ranging from +5.0% to -10.7%, average -2.75%. Decrease in LCPI had better cosmetic appearance. Range of motion post operatively increased or remained same as previous full motion in 84% of the patients. Union occurred in all patients by eight weeks. Few complications were seen. Results according to Mitchell and Adams criteria were excellent in 88% and good in 12%; while no poor results were recorded.

Conclusion: The results obtained in our study concluded that closed dome osteotomy is safe and effective treatment for the correction of cubitus varus deformity with few minor complications.

Keywords: Deformity correction, Paediatric osteotomy, Supracondylar fracture of humerus

INTRODUCTION

Cubitus varus deformity is the most common late complication after supracondylar fracture of distal humerus in children, incidence varying from 4% to 58% [1,2].

Elbow injuries are common in skeletally immature children, between 5-10 years of age [3,4]. Metaphyseal area of the distal humerus is the weakest region around the elbow, so supracondylar fractures are the most common elbow injuries. Also, the frequent falls in small children while playing, cycling or fall inside the house from bed, sofa has added to the increase in incidence. Non dominant side and boys have a more predilection to such injuries than dominant side and girls. Associated vascular injuries in 1% of the cases and nerve injuries involving median and radial nerve in atleast 7% of the cases adds to the concern [5,6]. Increased ligamentous laxity also correlates with the occurrence of supracondylar fracture. Fractures in this region need aggressive treatment and proper rehabilitation protocol to gain better functional outcome. Different methods have been used for the treatment of supracondylar fractures. Most can be reduced by manipulation and closed reduction, some require open reduction. Adequate reduction is assessed fluoroscopically by Baumann's angle, formed by the physeal line between the lateral condyle and the line touching distal humeral articular margins and perpendicular with the long axis of the humerus. Difficulty arises in maintenance of the reduction which can be done by immobilization, closed percutaneous pinning or internal fixation.

Cubitus varus or bow elbow or gunstock deformity is the result of malunion occurring as a complication of supracondylar fracture of the humerus. It occurs in only the extension type of supracondylar fracture of the humerus, causing a reduction or loss of the carrying angle.

Various aetiologies have been suggested. The usual aetiology of cubitus varus deformity is malunion of distal humeral fragment rather than growth disturbance [7]. Osteonecrosis with or without growth arrest is rare but a very important cause of varus deformity [8].

Cubitus varus deformity has no tendency for spontaneous correction but it always has to be corrected. Treatment options include:

- (a) Observation with expectant remodelling: Not appropriate because although hyperextension may remodel to some degree in a young child, in an older child little remodelling occurs even in the joint's plane of motion. Hence, it is not recommended.
- (b) Hemiepiphysiodesis and growth alteration: It is used to prevent cubitus varus deformity in a patient with medial growth arrest and progressive deformity, rather than correcting it. It has no role in a child with a normal physis.

- (c) Corrective Osteotomy: Osteotomy is the only way to correct a cubitus varus deformity with a high probability of success. Options include;
- Medial open wedge osteotomy, which causes lengthening of medial aspect of humerus causing stretching of ulnar nerve [9].
- Lateral closing wedge osteotomy with or without simultaneous correction of rotation, also known as French osteotomy [7,10].
- Step cut osteotomy.
- Arch osteotomy [11].
- Pentalateral osteotomy [12].
- Oblique osteotomy with derotation.
- Dome osteotomy [13].

The various osteotomies performed can be fixed using metal plates, stainless steel wires, screws and staples. Unstable internal fixation allows the osteotomy fragment to slip into a varus position in a number of patients [14].

It has been found that dome osteotomy provides maximum stability of maintaining the correction, avoids lateral condyle becoming more prominent and its scar is more cosmetically acceptable. [Table/Fig-1] shows the comparison between lateral closed wedge osteotomy and dome osteotomy in terms of lateral condyle prominence.

The technique of dome osteotomy was initially mentioned by Tachdijan but he gave only theoretical description of the technique [13]. This was followed by Higaki T and Ikuta Y who reported this procedure [15].

Kirschner wire fixation or plate fixation can be used to hold the fragments and elbow immobilized post operatively with a POP cast for three-four weeks. If the fragments can be stabilized with a rigid fixation, early post operative movements can be gained, thus giving a hope of good range of movements and excellent functional outcome.

Closed dome osteotomy has various advantages like a cosmetically better scar due to minimally invasive procedure, no lateral prominence of elbow, no lateral translation of humero-ulnar axis, all rotational and angulational deformities can be corrected simultaneously and early mobilization and rehabilitation [16].

This study was done to evaluate the results of closed dome osteotomy for correction of cubitus varus deformity, after malunited supracondylar fracture of humerus in children.

MATERIALS AND METHODS

The present prospective study consisted of 25 cases of either sex in children with malunited supracondylar fracture of distal humerus (cubitus varus deformity) admitted in orthopaedics department. This study was performed from June, 2010 to October, 2012.

The inclusion criteria were; age of patient less than 15 years, varus deformity due to malunited supracondylar fracture of humerus and

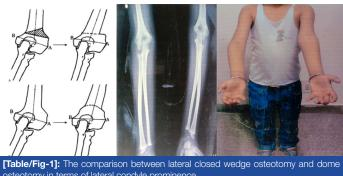

[Table/Fig-1]: Preoperative X-ray and clinical photo.

the parent's concern for cosmetic appearance of elbow.

The exclusion criteria included parent's/patient's refusal for surgery and age of patient more than 15 years.

An informed written consent of the parents was obtained before inclusion in this study. Approval from the Ethical Committee was taken for the study and inclusion of patients, in accordance with the Helsinki Declaration of 1975 (revised 2000).

Clinical history, general physical examination and local examination were performed. Patient was investigated for operative anaesthetic purposes. Supportive and prophylactic therapy in form of physiotherapy was given.

Preoperative Assessment

Anterio-posterior and lateral radiographs of elbow were taken with elbow in full extension and forearm in full supination [Table/Fig-2]. The humerus-elbow-wrist angle was measured on both sides using the Oppenheim method and the angle of correction was estimated [Table/Fig-3]. The LCPI was calculated on the affected side as described by Wong HK [17], using the formula {LCPI= (AB-BC)/ AC*100}, where B is the crosslink between a line connecting the lateral prominence A, the medial prominence C and the longitudional mid-humeral axis [Table/Fig-4]. Range of motion of the affected elbow was noted, along with complaints of cosmesis, pain and loss of motor power and sensation.

Preoperative Plan for Osteotomy

The mid humeral axis was drawn over the Anterio-posterior (AP) radiograph of the affected side. A point (point O) was marked where this axis cut the olecranon fossa, another point (point A) was marked at the junction of lateral condylar epiphysis with distal humerus. Point O and point A were joined. Then the angle of correction making OA as base was drawn. Another point was made where this angle cut the distal humerus (point B). Now O becomes the centre of the dome and OB the radius of the dome. With this radius a dome was drawn. The arc of the dome was the proposed site of osteotomy as shown in [Table/Fig-5].

Surgical Technique

All the necessary aseptic precautions and preparations were done for the surgery. A Moore's pin was passed from posterior to anterior just proximal to olecranon fossa and perpendicular to the coronal plane of humerus. A stab incision was given at the margins of humerus and periosteum elevated. Multiple holes in a dome shape

[Table/Fig-3]: Humerus-elbow-wrist angle measured using the Oppenheim method. [Table/Fig-4]: Calculating the lateral condylar prominence index.

Partap Singh Verka et al., Management of Cubitus Varus Deformity in Children by Closed Dome Osteotomy

were drilled with help of Small Dynamic Compression Plate (SDCP) Mounted on the moore's pin which was used as jig. A K-wire was passed distal to the osteotomy site, parallel to the articular surface. Another K-wire was passed parallel to this wire. Two K-wires were also passed proximal to osteotomy site from lateral to medial side. The osteotomy holes were connected with help of 10 mm osteotome to complete the break in the bone. Deformity was corrected under fluoroscopy by translating the distal fragment and derotating if required. The K-wires were connected with mini external fixator which was used as lateral tension band. An additional K-wire was used if stability was in doubt. In addition, a ledge excision was done prior to dome osteotomy in cases where anterior ledge was present which restricted the flexion movement at elbow.

Postoperative Protocol

The limb was put to rest in an arm sling. Exercise was started once the patient was pain free. Postoperative X-ray was taken [Table/ Fig-6], carrying angle and LCPI were calculated. X-ray was repeated after four weeks. K-wires and fixator were removed when there was sufficient union. Follow up was done every four weeks with X-rays till complete radiological union and complete expected results were obtained. At final follow up carrying angle, LCPI and range of motion at elbow were checked [Table/Fig-7]. Parents and patients were asked about the cosmetic satisfaction with results. Result was graded according to Mitchell and Adams Criteria [18] as under:

- 1. **Excellent:** Change in the carrying angle of less than 5° , restriction of movement in any plane less than 10° .
- 2. **Good:** Change in the carrying angle from 5° to 15° (i.e., not beyond cubitus rectus), restriction of flexion, extension or

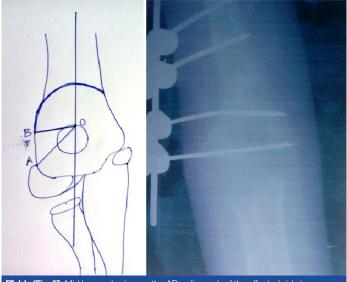

[Table/Fig-5]: Mid humeral axis over the AP radiograph of the affected side to propose the site of osteotomy; [Table/Fig-6]: Postoperative X-ray.

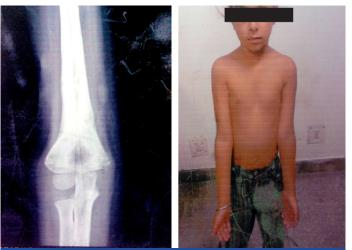

[Table/Fig-7]: Final follow-up X-ray and clinical photo.

rotation by 10° to 20° .

3. **Unsatisfactory:** When the changes surpass the above mentioned limits.

RESULTS

In our study, 68% of the cases were male, rest female. Almost 84% of the patients were in 5-10 years of age group while remaining 16% were of one to five years of age. Nearby, 56% of the cases involved left sided deformity while remaining 44% had right side involvement.

Carrying angle on the normal side was more in females (average 11.5°) than in males (average 10.1°). Carrying angle on the affected side pre operatively and post operatively is shown in [Table/Fig-8].

Degree of deformity, calculated by subtracting the carrying angle on affected side from the carrying angle on normal side, was found to be 11° to 20° in 16% of the patients, 21° to 30° in 36% of patients, more than 30° in 48% of patients, while no patient had 0° to 10° of deformity.

Lateral Condyle Prominent Index (LCPI)

Pre operative LCPI ranged from -7.60% to +10.64%, average being +1.18%. Post operative LCPI decreased, ranging from -9.09% to +3.00%, average being -2.75%. Change in LCPI ranged from +5.0% to -10.7%, with an average of -2.75%. Decrease in LCPI resulted in better cosmetic appearance of elbow after surgery.

Range of Motion at the Elbow

Pre operatively eight patients (32%) had limitation of flexion while three pateints (12%) had limited extension. Rest 14 patients (56%) had normal range of motion at the elbow. Post operative range of motion is shown in [Table/Fig-9].

Complications

In this series no long term complications were observed. A few complications occurred are as shown in [Table/Fig-10]. One case of radial nerve neurapraxia occurred which recovered within three months period.

Time of Osteotomy Union

Time of union ranged from four to eight weeks with an average of 6.3 weeks. Union occurred within four weeks in three cases (12%), while 15 cases (60%) showed union time from four to six weeks. Rest seven cases (28%) showed union within eight weeks.

| Carrying angle (Pre operative) | No of Patients | Percentage | Carrying angle (Post operative) | No of patients | Percentage | |
|--|-------------------|------------|---------------------------------------|----------------|------------|--|
| 0° to -10° | 5 | 20.0 | 0° to 5° | 2 | 8.0 | |
| -11° to -20° | 13 | 52.0 | 6° to 10° | 14 | 56.0 | |
| Less than -20° | 7 | 28.0 | >10° | 9 | 36.0 | |
| Total | 25 | 100.0 | Total | 25 | 100.0 | |
| [Table/Fig-8]: Carrying angle on the affected side pre operatively and post operatively. | | | | | | |

| Postoperatively Range of Motion | No of patients | Percentage | | | |
|---|---------------------------------|------------|--|--|--|
| Increased | 11 | 44 | | | |
| Decreased | 0°-10° 3 11°-20° 1 >20° 0 | 16 | | | |
| Full prior motion who regained their full range | 10 | 40 | | | |
| Total | 25 | 100 | | | |
| [Table/Fig-9]: Post operative range of motion at elbow. | | | | | |

Evaluation of results

In our series we were able to achieve our aim of cosmetic correction of varus which the patients and their parents reported subjectively also. According to Mitchell and Adams Criteria, result are shown in [Table/Fig-11].

| Complications | No of patients | %age | | | | |
|--------------------------------|----------------|------|--|--|--|--|
| Neurological injury | 1 | 4 | | | | |
| Vascular injury | 0 | 0 | | | | |
| Postoperative oedema | 4 | 16 | | | | |
| Infection | 4 | 16 | | | | |
| Loss of correction | 0 | 0 | | | | |
| Implant failure | 0 | 0 | | | | |
| Scar | 0 | 0 | | | | |
| Lateral bump | 0 | 0 | | | | |
| Total | 9 | 36 | | | | |
| [Table/Fig-10]: Complications. | | | | | | |

Results No of patients %age Excellent 22 88 03 12 Good Poor 00 00 Total 25 100 [Table/Fig-11]: Results of our study according to Mitchell and Adams criteria.

DISCUSSION

Cubitus varus is one of the most common complication of supracondylar fracture of humerus in children treated with non operative management without reduction and fixation, incidence of which varies from 4% to 58%. Most surgeons consider the deformity to result from inadequate reduction that leaves a residual rotatory deformity that can collapse into medial tilt and result in a varus deformity. In India, such injuries are still commonly handled by local bone setters rather than a certified orthopaedician. Most of the patients in this series were mainly the result of this practice. All the cases were treated conservatively with no history of any associated injuries. In cubitus varus, child often presents to improve the unsightly deformity, functionally the limb is not greatly disturbed.

In this study, all 25 cases presented for correction of deformity, eight patients had associated restricted movements at elbow joint due to anterior ledge. Parent's concern was the major indication for surgery.

The lateral closing wedge osteotomy is the most commonly used procedure to correct the deformity. However, the appearance of the joint post surgery is different from the unaffected side, although the carrying angle was matched. Since this procedure does not allow translation of the distal humerus, the residual cosmetic appearance might be due to a radial shift of distal fragment causing a protrusion of the lateral condyle. Wong HK et al., reported an incidence of 64% of this complication in a series of 22 patients [17].

Apart from lateral condylar prominence, lateral closing wedge osteotomy has another pitfall, the centre of rotation of distal humeral fragment is located at the medial cortex, making a large rotation arc necessary for correction of deformity. This results in further tightening of the already contracted medial structures and a large varus movement acting on the osteotomy site. In this situation, the osteotomy is mechanically unstable and loss of correction would occur easily if the fixation were inadequate [19].

On the other hand, dome osteotomy uses the midline of the humerus as the centre of rotation, therefore the distal fragment does not shift laterally and is thus prevented from becoming prominent. Also, the Ippolito E et al., reported 60% patients with unattractive post operative scar after open dome osteotomy [21]. However, we performed percutaneous dome osteotomy. So none of the patient had unattractive scar except one in whom ledge excision was done.

Male to female ratio was 17:8 and the age group of our patients was 4 to 10 years with an average of 7.7 years.

In the past, open approach either with triceps splitting or olecranon osteotomy was used to approach distal humerus. Reduction was fixed using various mechanisms. Langenskiold A and Kivilaakso R used a metal plate with screw for internal fixation [22]. Carlson CS Jr and Rosman MA described use of lateral closing wedge osteotomy with staple fixation [23]. French PR advised a lateral closing wedge osteotomy and internal fixation with two parallel screws and stainless steel wire [24].

In this study, only stab incisions were given to reach at the osteotomy site under fluoroscopic guidance and reduction was fixed with mini external fixator on lateral side. This stable fixation allowed us to commence physiotherapy in immediate post operative period.

In our series 21 out of 25 patients (84%) reported no loss of range of motion arc and four patients had loss of range of motion. In contrast, all series of French osteotomy reported loss of range of motion arc in a significant number of patients. Bellemore M et al., reported loss of range of motion in 77% of patients after French osteotomy [25]. Considering the results of our study, we are not aware of any previous study in which 44% patients reported gain in range of motion arc and 40% patients reported no loss or gain in range of motion arc. This can be attributed to early commencement of physiotherapy actively and passively which was possible due to stable fixation. Other contributory factors were minimal soft tissue handling and prevention of anterior angulation.

Upon analysing the results we found that 22 out of 25 patients carrying angle was within 5° of contralateral elbow which was assigned as excellent outcome.

In all series of dome osteotomy, LCPI improved indicating that dome osteotomy is better than French osteotomy in term of prevention of lateral condyle from being prominent.

In a study done by Tien YC et al., on 15 patients, the pre operative carrying angle ranging from 19° to 31° varus showed improvement to post operative carrying angle ranging from 7° to 15° valgus. Also, the pre operative and post operative differences of LCPI ranged from -67% to +6%, average being -30.1% [16].

Our study showed the same improvement in LCPI which improved in all but one patient gave good cosmetic outcome after a surgery which was done primarily for cosmetic purpose.

In this study we did not find any loss of correction and one of our patient suffered from complications like neuropraxia of radial nerve and four of our patients suffers from superficial pin tract infection and none of our patient suffers from complications like brachial artery aneurysm, haematoma formation etc., which was seen in previous groups. All patients in our series were willing to get the surgery repeated under same circumstances.

In our observation, we found that in younger age group rotation of dome and correction of deformity was easier which was difficult in older age group due to tight soft tissue structures.

In our study, the results of deformity correction, in terms of elbow range of motion, were comparable to lateral closed wedge osteotomy in various other studies. The outcome in terms of lateral condyle prominence, cosmesis, maintenance of correction and complications were superior in our study as compared to lateral closing wedge osteotomy in other studies [26]. The results of percutaneous dome osteotomy for correction of post traumatic cubitus varus in our series were comparable to those of lateral closing wedge osteotomy by various authors in terms of preservation of elbow movement and superior in terms of lateral condyle prominence, maintenance of correction, cosmetic outcome and complication. Such superior results were attributed to thorough pre operative planning and meticulous intraoperative procedure along with percutaneous technique and mini external fixator used which gave stable fixation for early rehabilitation.

LIMITATION

Most of the patients visiting in orthopaedics department with supracondylar fracture of humerus having cubitus varus deformity were of lower socio-economic strata and from far fetched areas. Loss of follow was a major limitation of this study.

CONCLUSION

Closed dome osteotomy for the correction of cubitus varus deformity is safe and effective method which gives near normal elbow and no post operative scar, cosmetically more acceptable to the parents.

REFERENCES

- [1] Hayer A. Treatment of supracondylar fracture of the humerus by skeletal traction in abduction splint. J Bone Joint Surg Am. 1952;54:623-37.
- [2] Piggot J, Graham MK, McCoy GF. Supracondylar fracture of the humerus in children: Treatment by straight lateral contraction. J Bone Joint Surg. 1986;68:577-83.
- [3] Henrikson B. Supracondylar fracture of the humerus in children. A late review of end-results with special reference to the cause of deformity, disability and complications. Acta Chir Scand Suppl. 1966;369:1–72.
- [4] Wilson PD. Fractures and dislocation in the region of the elbow. Surg Gynaecol Obstet. 1933;56:335-59.
- [5] Cramer KE, Green NE, Devito DP. Incidence of anterior interosseous nerve palsy in supracondylar humerus fractures in children. J Pediatr Orthop. 1993;13(4):502-05.
- [6] Spinner M, Schreiber SN. Anterior interosseous-nerve paralysis as a complication of supracondylar fracture of the humerus in children. J Bone Joint Surg Am. 1969;51(8):1584-90.
- [7] Oppenheim WL, Clader TJ, Smith C, Bayer M. Supracondylar humeral osteotomy for traumatic childhood cubitusvarus deformity. Clin Orthop Relat Res. 1984;(188):34-39.

- [8] Noonan KJ, Jones JW. Recurrent supracondylar humerus fracture following prior malunion. Lowa Orthop J. 2001;21:8-12.
 [9] King D, Sector C. Bow elbow (cubitusvarus). J Bone Joint Surg Am. 1951;33:572-
- 76.[10] Devnani AS. Lateral closing wedge osteotomy of humerus for post traumatic
- cubitusvarus in children. Injury. 1997;28:643-47. [11] Matsushita T, Nagano A. Arc osteotomy of the humerus to correct cubitusvarus.
- Clin Orthop. 1997;336:111-15.
- [12] Laupatlarakasem W, Mahaisavariya B, Kowsuwon W. Pentalateral osteotomy for cubitus varus: clinical experience of new technique. J Bone Surg Br. 1989;71:667-70.
- [13] Tachdjian MR. Osteotomy of distal humerus for correction of cubitusvarus. In: Smith AB, ed. Pediatric Orthopaedics. Philadelphia. WB Saunders, 1972:1588-91.
- [14] Roach JW, Hernandez MA. Corrective osteotomy for cubitusvarus deformity. J Paediatr Orthop. 1994;14:487.
- [15] Higaki T, Ikuta Y. The new operational method of the closed osteotomy for children with varus deformity of the elbow joint. J Jpn Orthop. 1982;31:300-05.
- [16] Tien YC, Chin HW, Lin GT. Dome corrective osteotomy for cubitus varus deformity. Clin Orthop Rel Res. 2000;380:158-66.
- [17] Wong HK, Lee EH, Balasubramaniam P. The lateral condylar prominence. A complication of supracondylar osteotomy for cubitus varus. J Bone Joint Surg Br. 1990;72(5):859–61.
- [18] Mitchell WJ, Adams JP. Supracondylar fractures of the humerus in children, a ten years review. J Am Med Assn. 1961;175:573.
- [19] El-Adl W. The equal limbs lateral closing wedge osteotomy for correction of cubitusvarus in children. Acta Orthop Belg. 2007;73(5):580-87.
- [20] Kumar D, Singh S, Kumar S, Srikant TH, Rai T. Clinical outcome of dome osteotomy in cubitus varus. MOJ Orthop Rheumatol. 2014;1(4):00022.
- [21] Ippolito E, Moneta MR, D'arrigo C. Post-traumatic cubitus varus. Long-term follow-up of corrective supracondylar humeral osteotomy in children. J Bone Joint Surg Am. 1990;72(5):757-65.
- [22] Langenskiold A, Kivilaakso R. Varus and valgus deformity of the elbow following supracondylar fracture of the humerus. Acta Orthop Scand. 1967;38:313-20.
- [23] Carlson CS Jr, Rosman MA. Cubitusvarus: A new and simple technique for correction. J Paediatr Orthop. 1982;2(2):199-201.
- [24] French PR. Varus deformity of the elbow following supracondylar fracture of the humerus in children. Lancet. 1959;1:439-41.
- [25] Bellemore M, Barrettl, Middleton R. Supracondylar osteotomy of the humerus for correction of cubitusvarus. J Bone Joint Surg. 1984;66:566-72.
- [26] Pankaj A, Dua A, Malhotra R, Bhan S. Dome osteotomy for post traumatic cubitusvarus: A Surgical technique to avoid lateral condylar prominence. J Pediatr Orthop. 2006;26(1):61-66.

PARTICULARS OF CONTRIBUTORS:

- 1. Associate Professor, Department of Orthopaedics, Government Medical College, Amritsar, Punjab, India.
- 2. Junior Resident, Department of Orthopaedics, Government Medical College, Amritsar, Punjab, India.
- 3. Junior Resident, Department of Orthopaedics, Government Medical College, Amritsar, Punjab, India.

NAME, ADDRESS, E-MAIL ID OF THE CORRESPONDING AUTHOR:

Dr Partap Singh Verka, Associate Professor and Incharge, Orthopaedics Unit No. 2; 1st Floor, Guru Nanak Dev Hospital, Majitha Road, Amritsar-143001, Punjab, India. E-mail: singhdr.partap@yahoo.in

FINANCIAL OR OTHER COMPETING INTERESTS: None.

Date of Submission: Sep 22, 2016 Date of Peer Review: Oct 25, 2016 Date of Acceptance: Nov 19, 2016 Date of Publishing: Mar 01, 2017